1

Supplementary file 4: Showing the risk (%) of AcomAC aneurysms associated with mild to moderate A1 asymmetry ratio (≤1.5) and substantial A1 asymmetry ratios (>1.5). A1= the first segment of anterior cerebral artery, AcomAC = anterior communicating artery complex



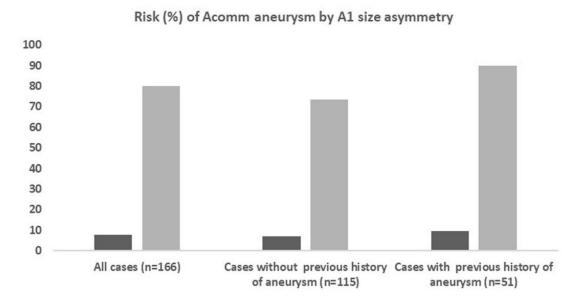

■ Mild to moderate A1 asymmetry ratio (≤1.5) ■ Substantial to severe A1 asymmetry ratio (>1.5)